# Hip Bursitis



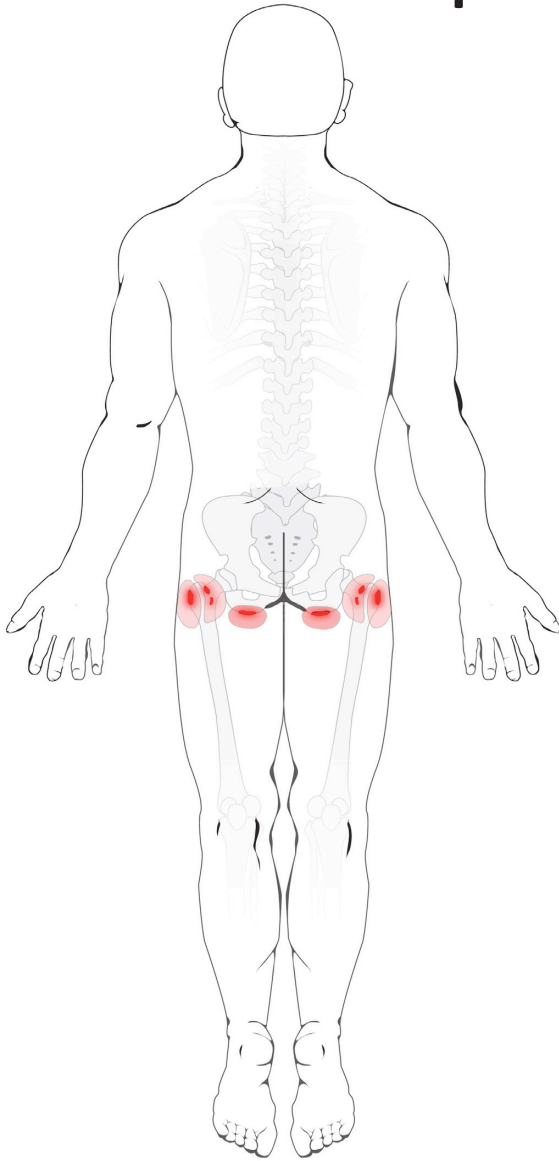

## Normal Anatomy

Hip Joint Capsule

Hip Joint Cartilage

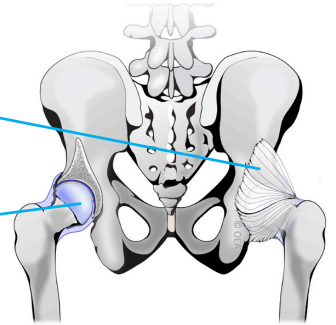

## Normal Hip Bursae

Trochanteric Bursa

Gluteal Bursae

Ischial Bursa



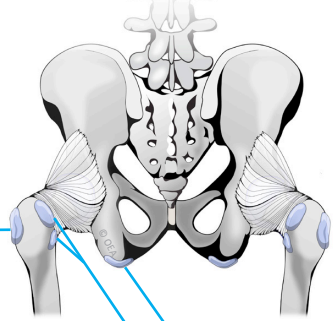

## Inflamed Hip Bursae

